Anatomy of the Ciliary Ganglion



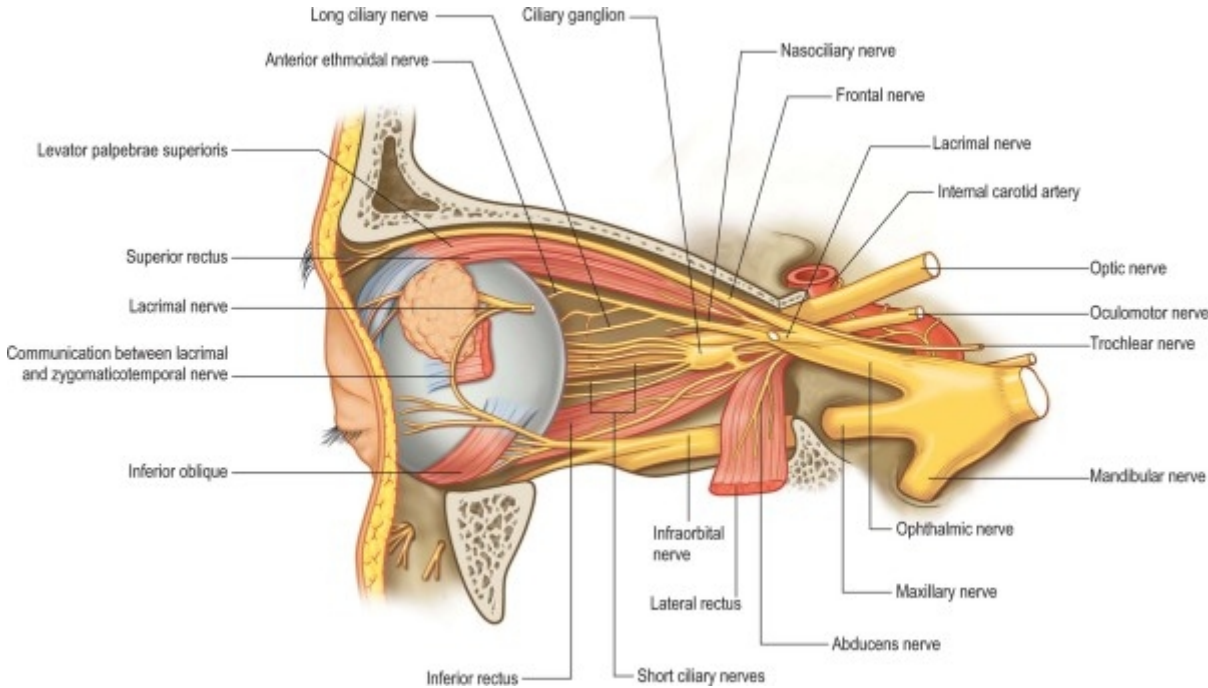

Ciliary Ganglion and Nerves of the Orbit



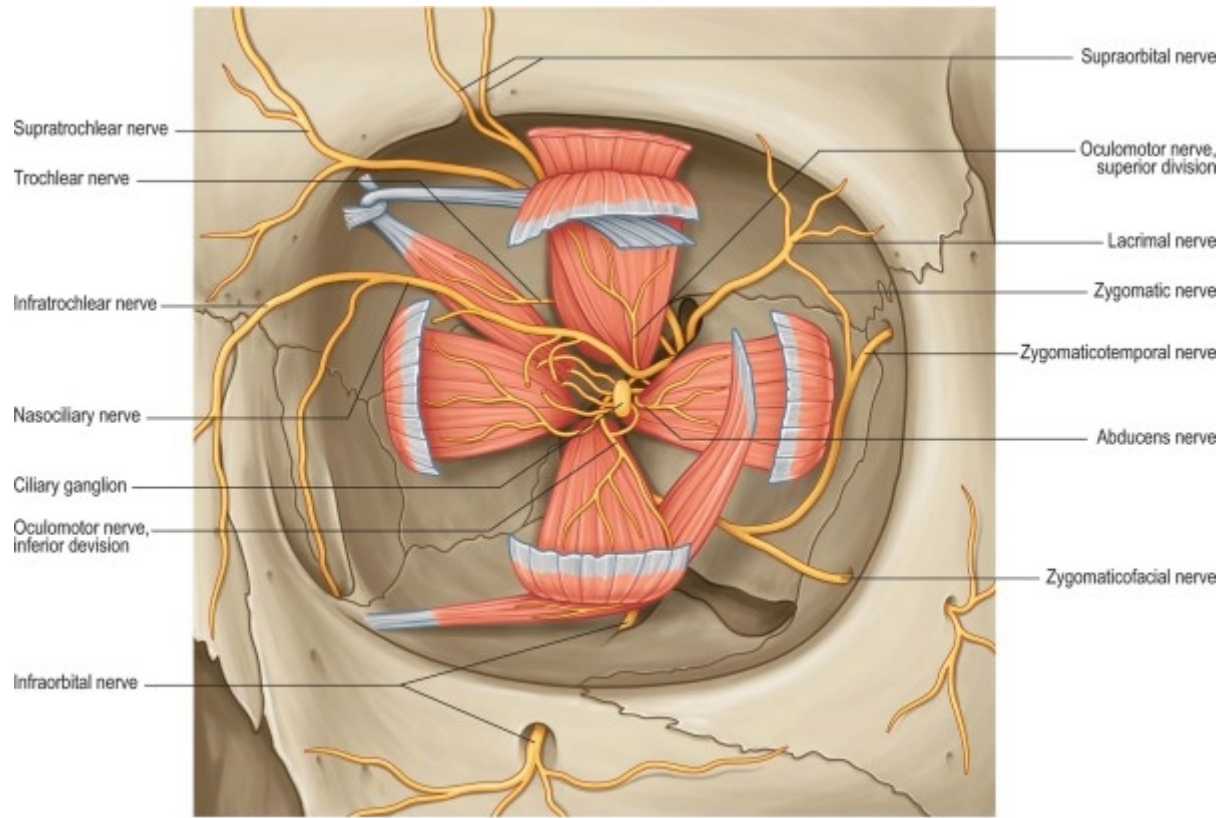

Nerves of the Ciliary Ganglion

