Pectoral Region



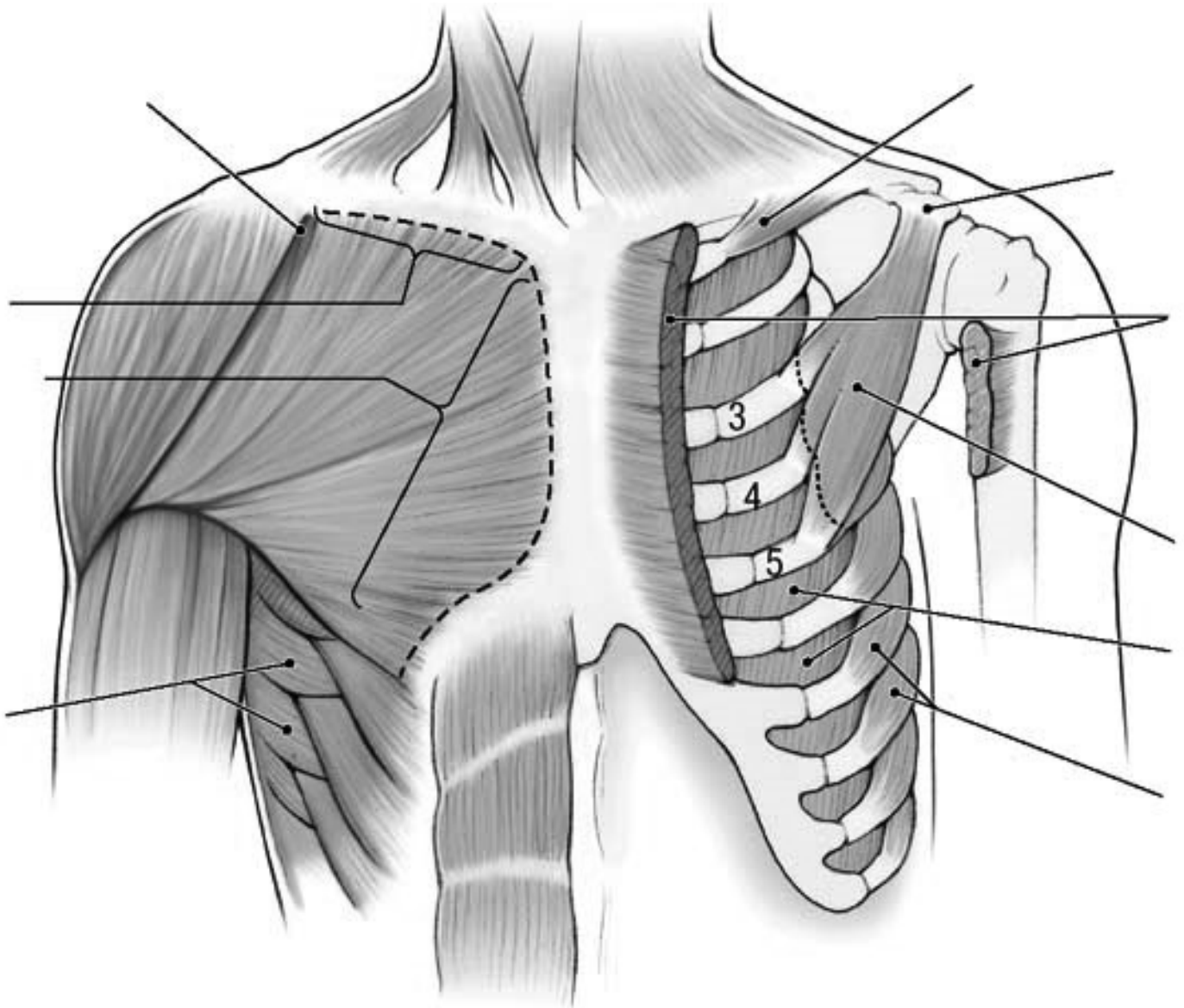

Walls of the Axilla



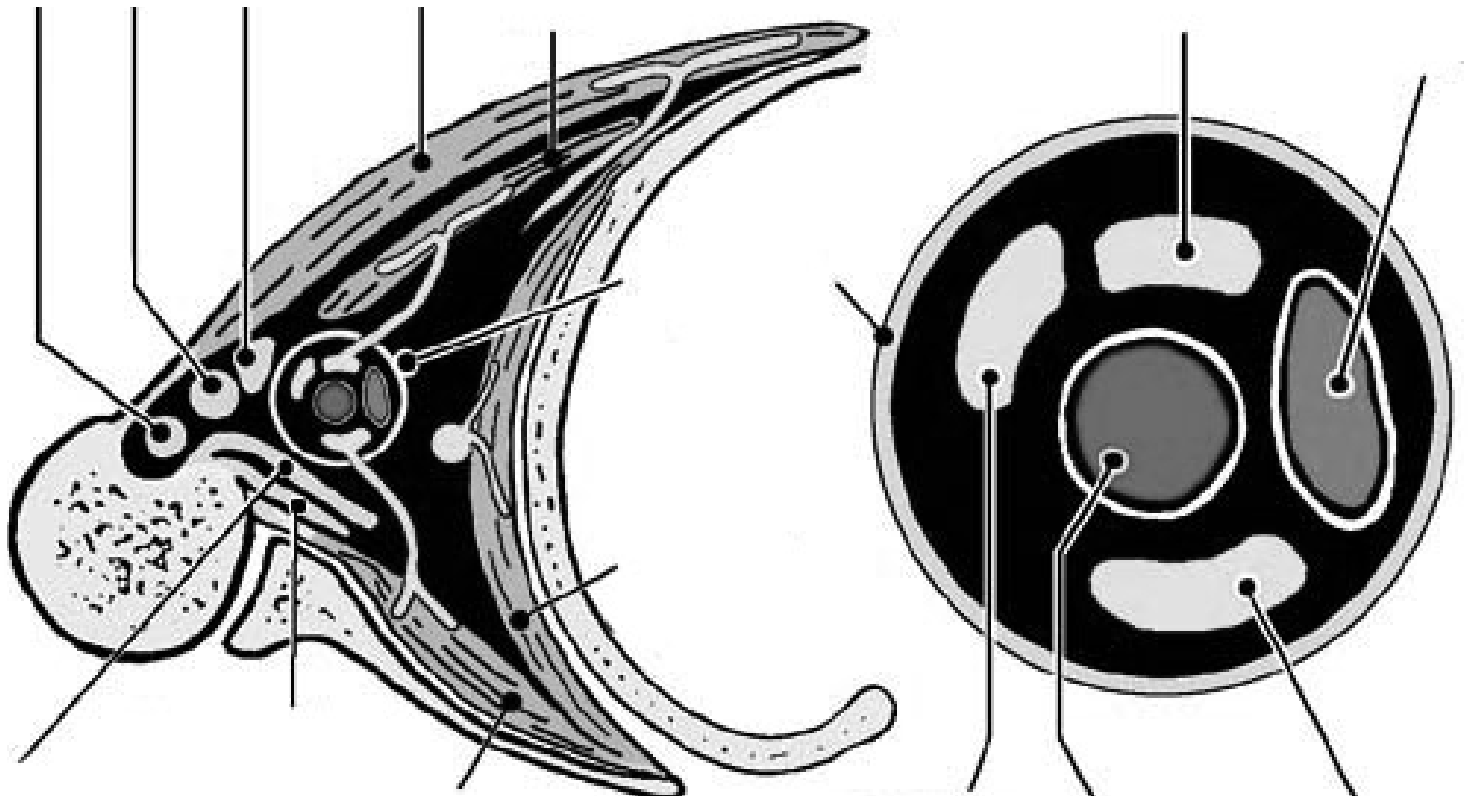

Axillary Artery



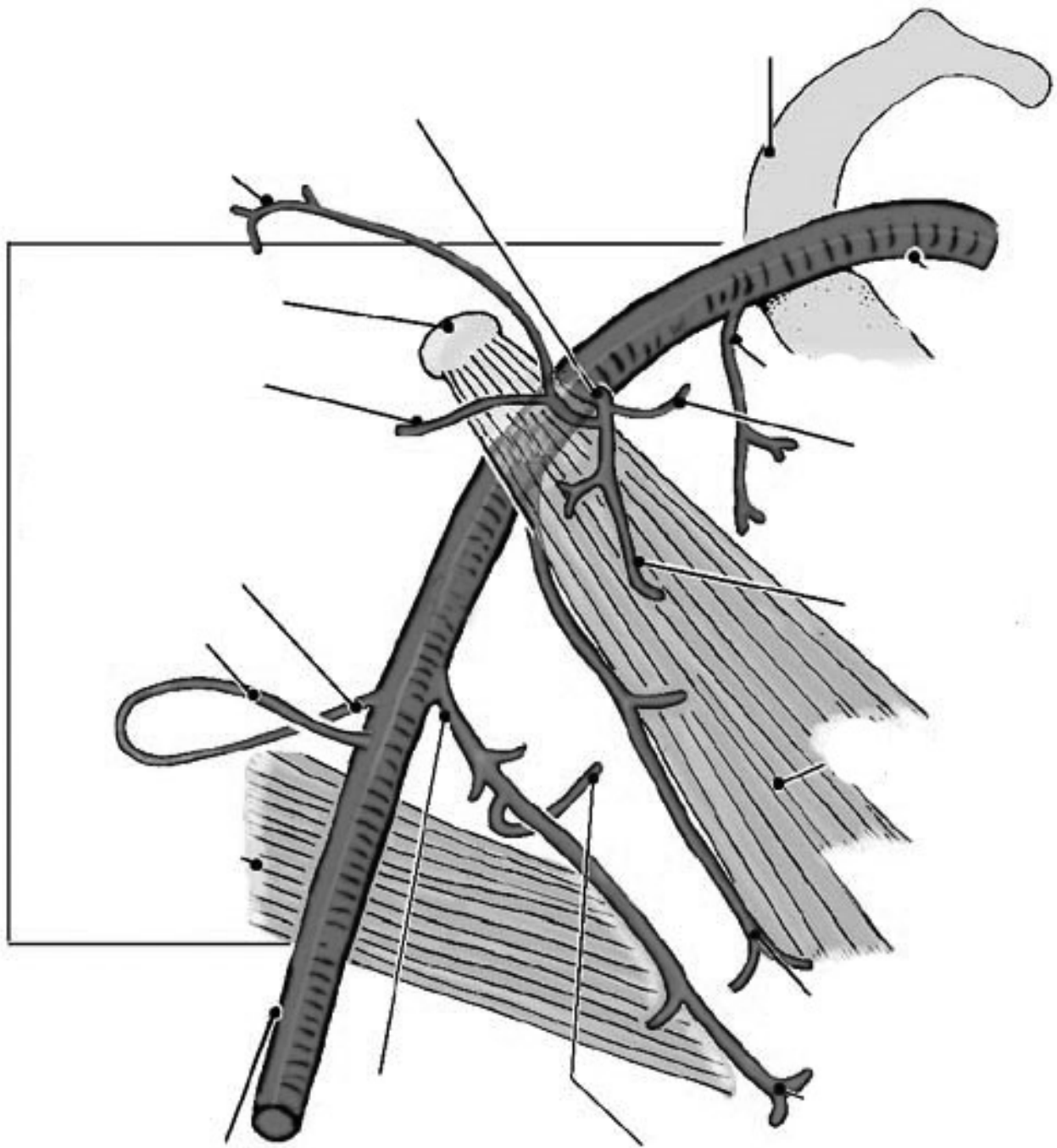

Brachial Plexus and Axillary Artery



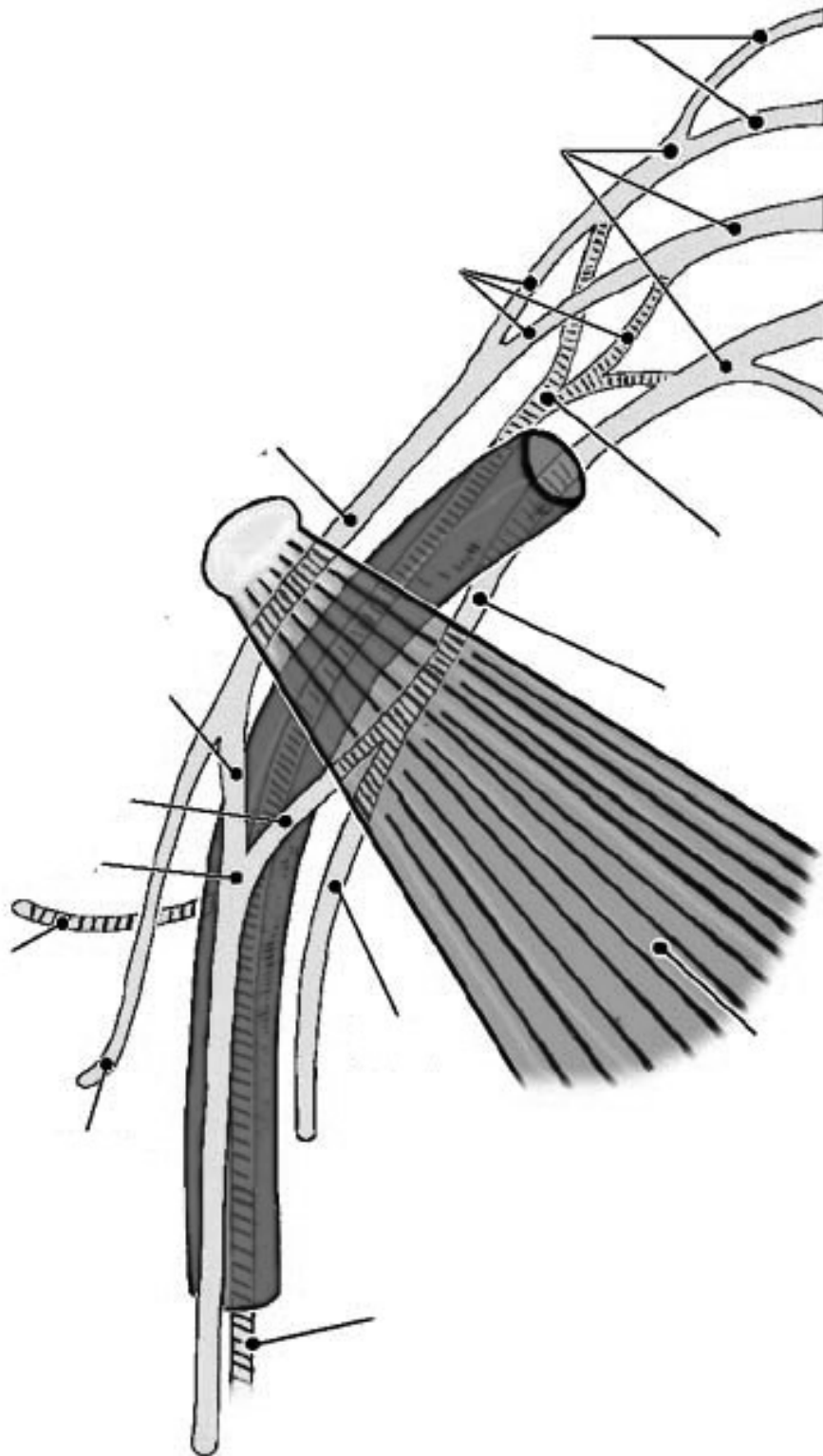

Axilla – Posterior Wall and Posterior Cord



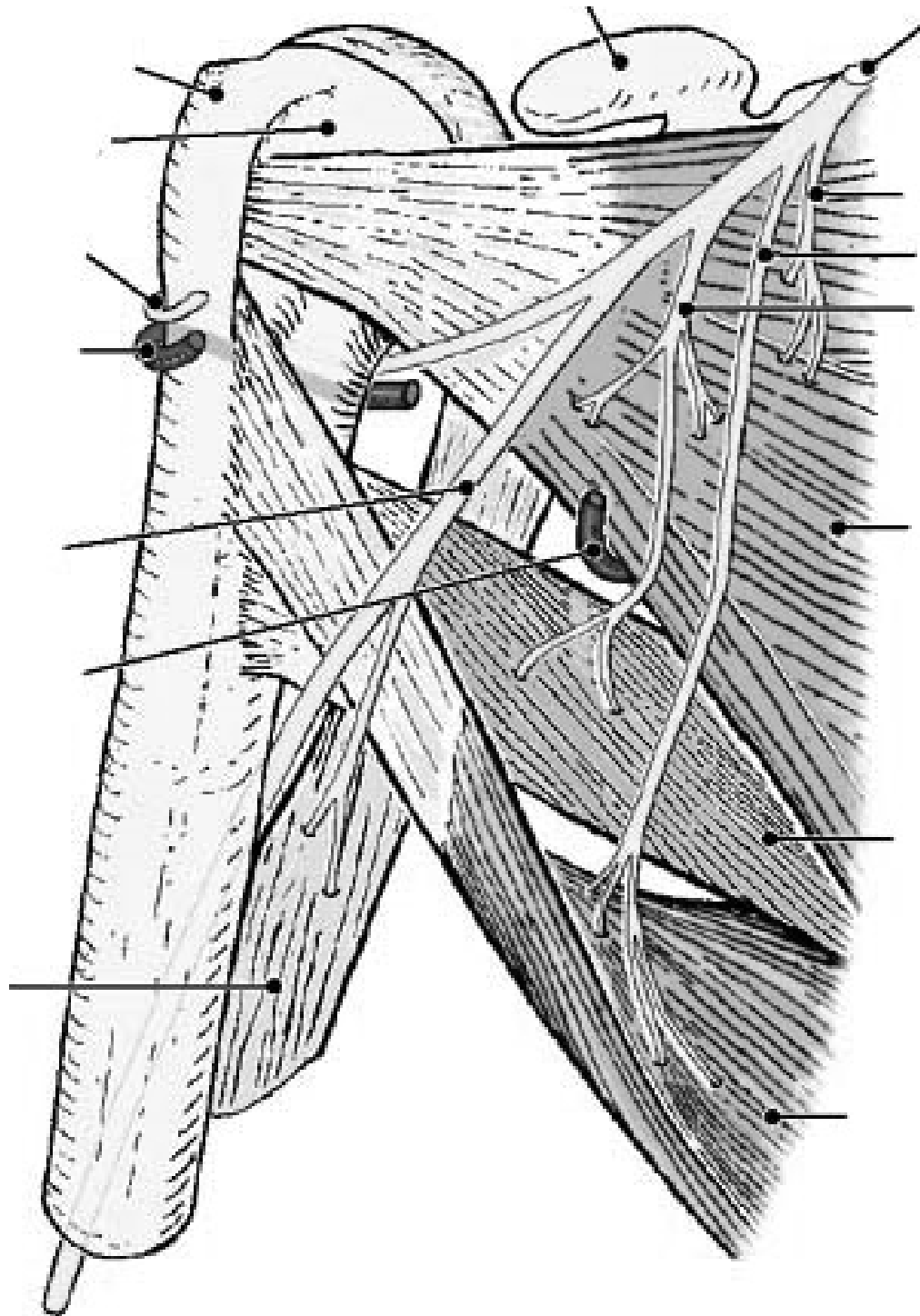

Brachial Plexus – Roots, Trunks, and Divisions



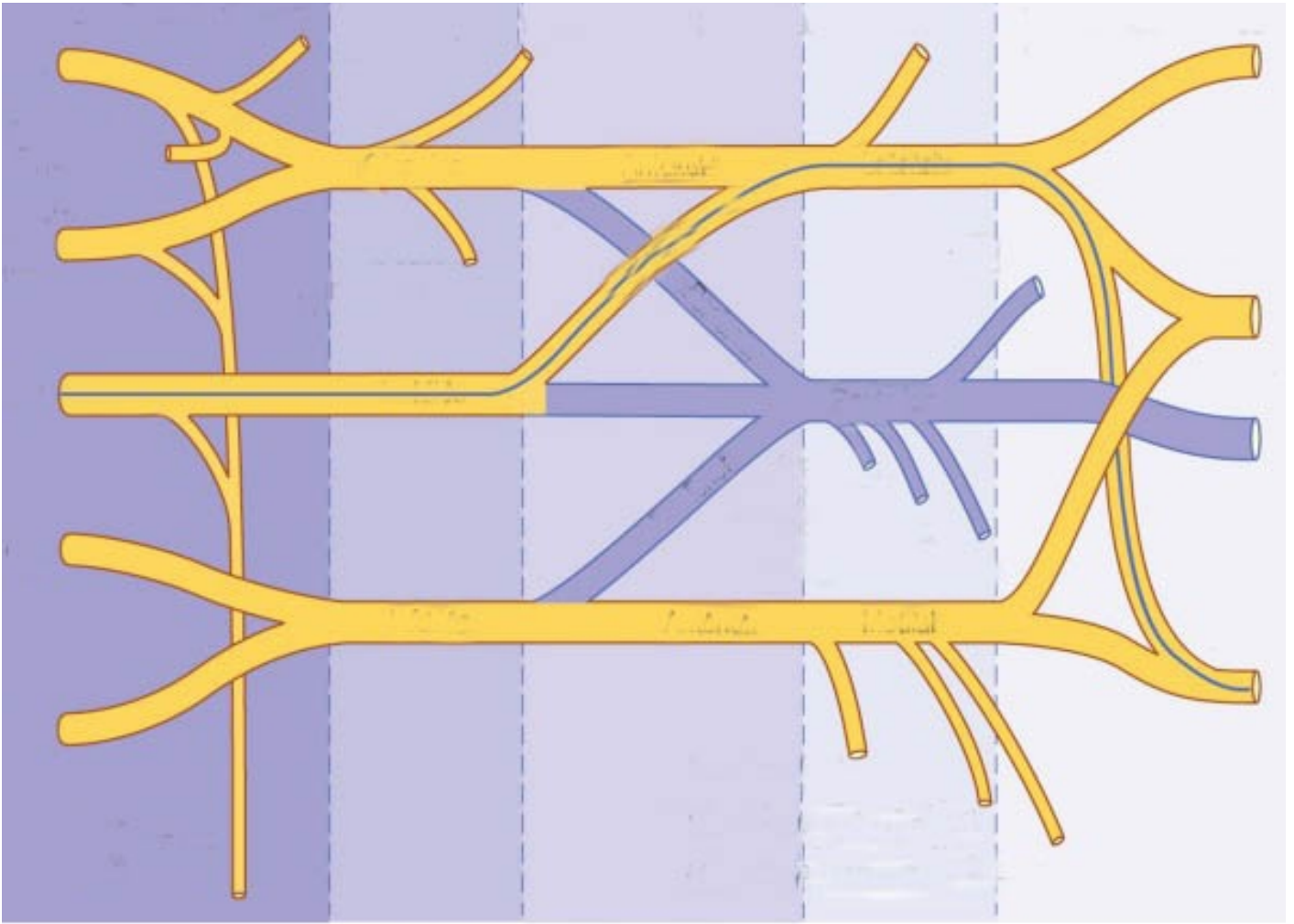

Brachial Plexus – Cords



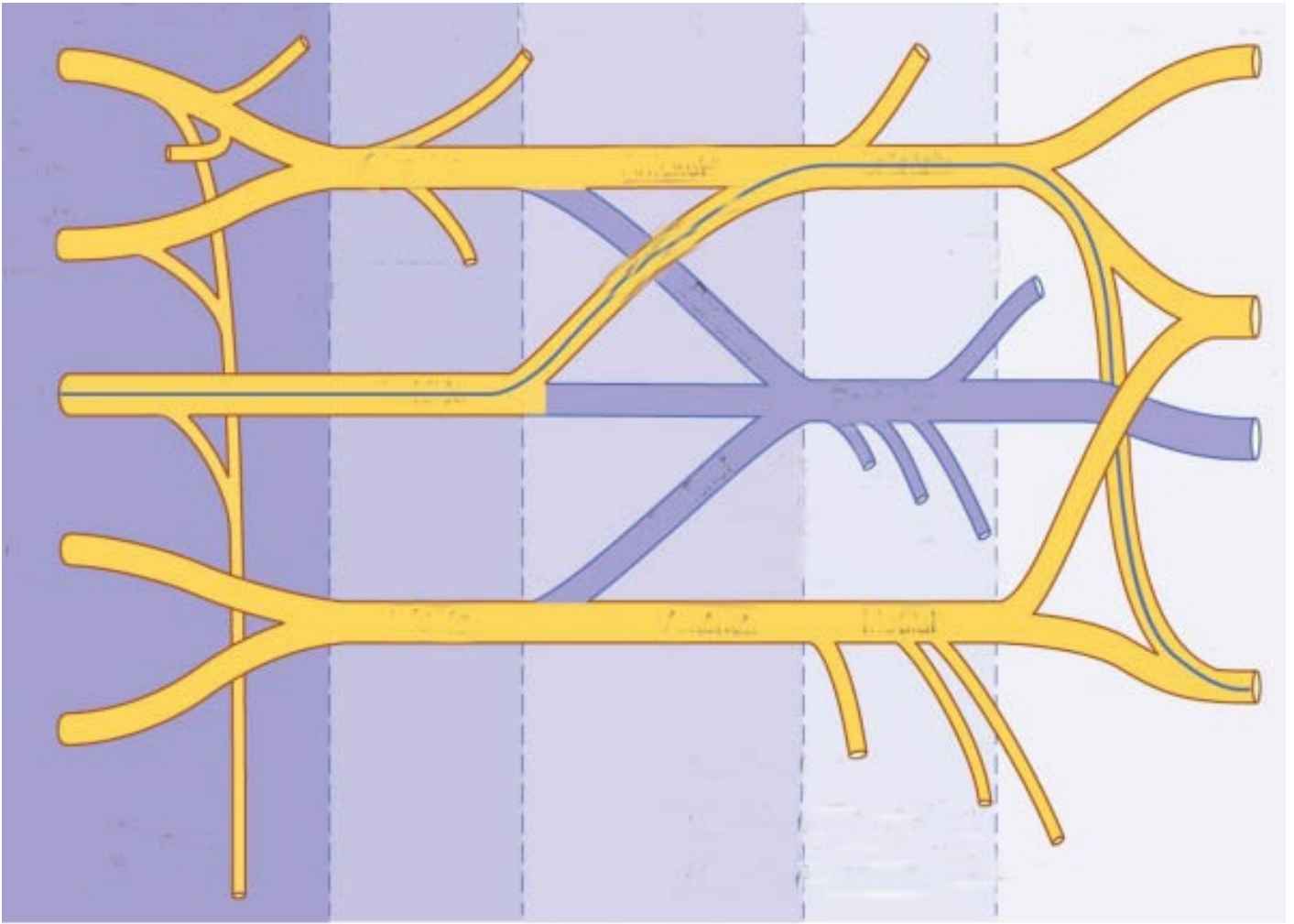

Brachial Plexus – Terminal Branches



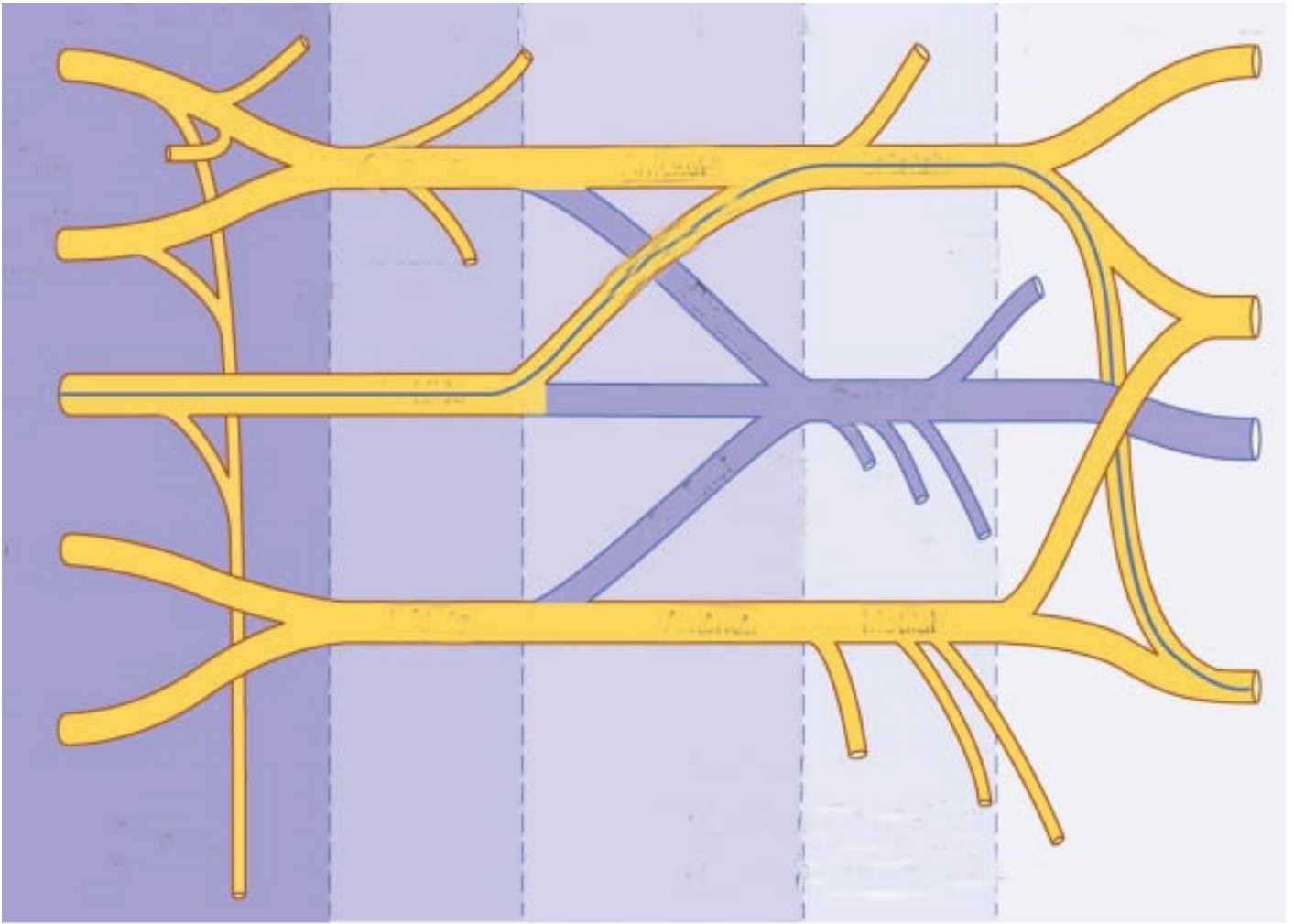

Axilla – Summary and Clinical Note

