

Cranial Nerves – Base of Brain

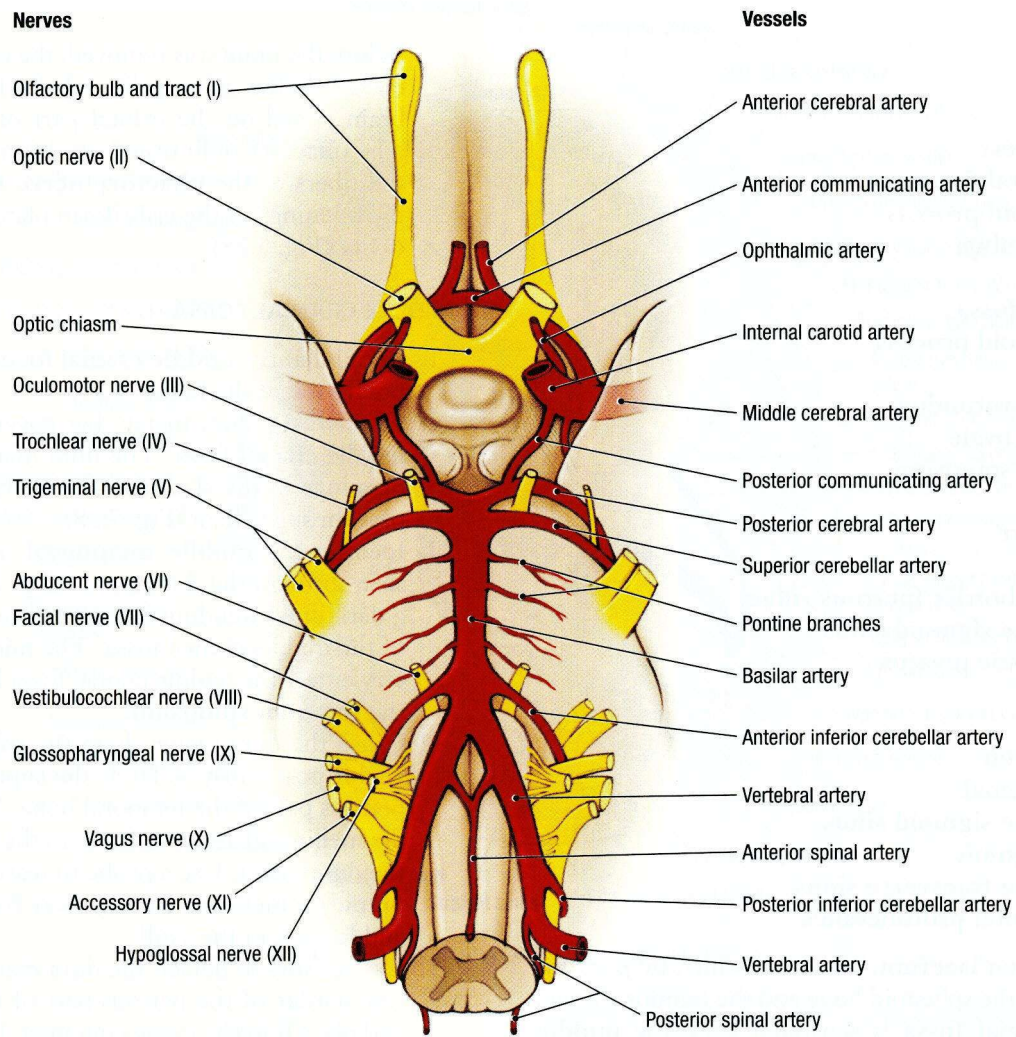

Figure 7.26. Blood vessels and cranial nerves at the base of the brain.

The Three Cranial Fossa

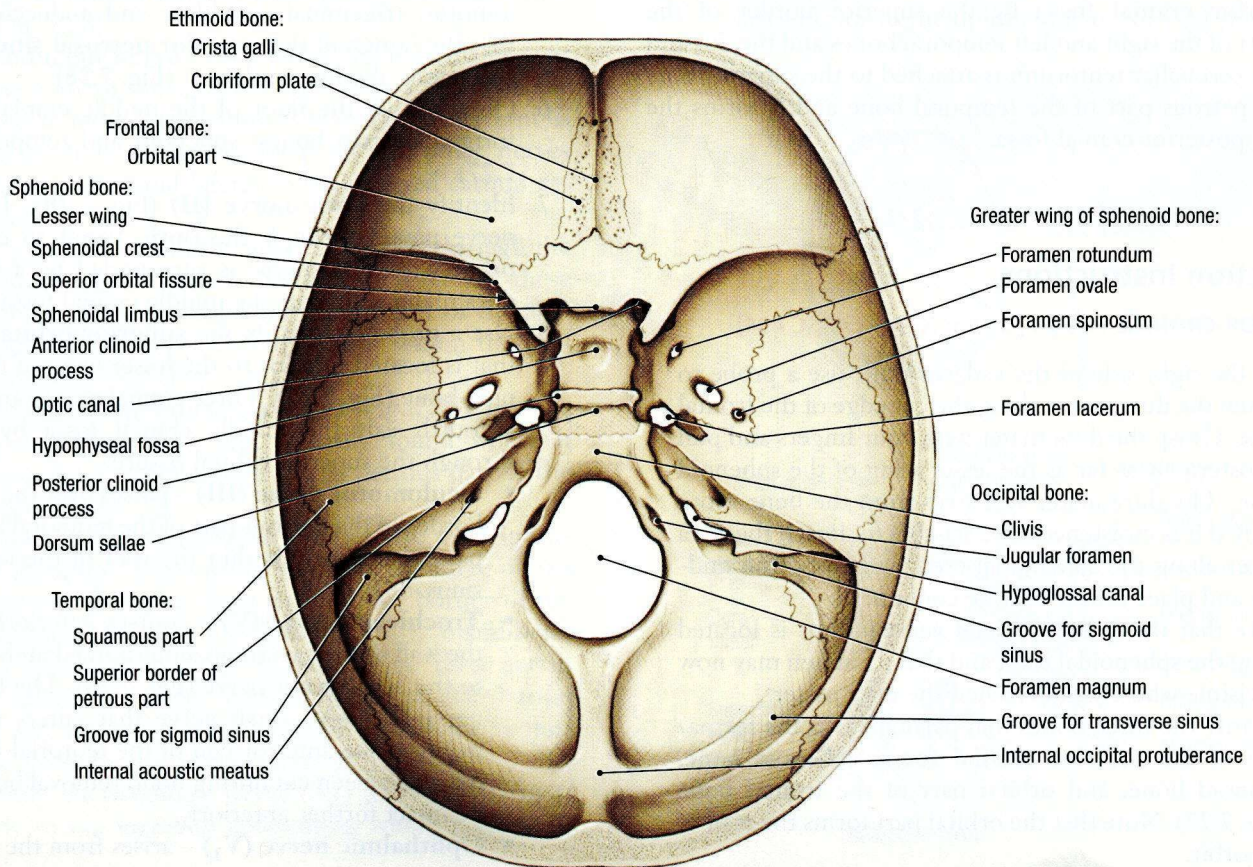

Figure 7.27. Features of the three cranial fossae.

Nerves and Vessels in the Cranial Fossae

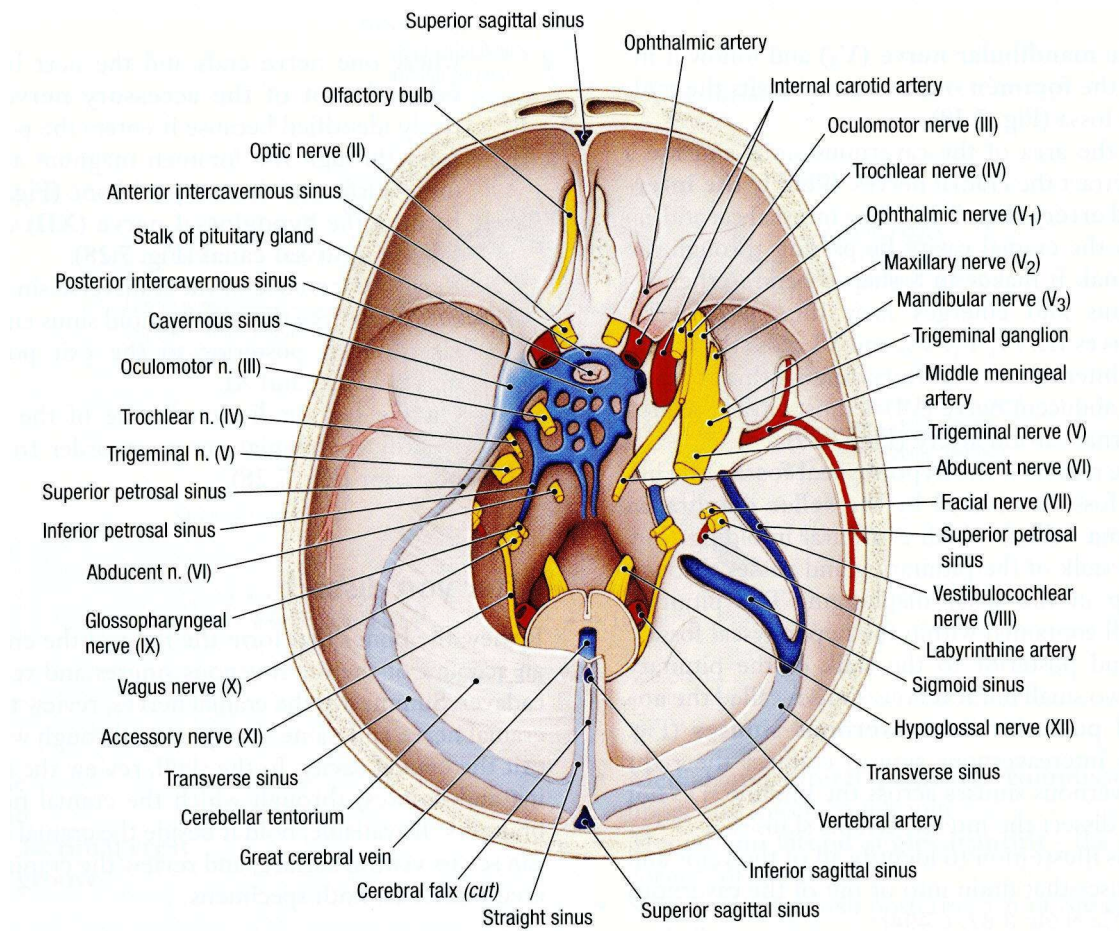

Figure 7.28. Nerves and vessels in the cranial fossae.

Cavernous Sinus – Coronal Section



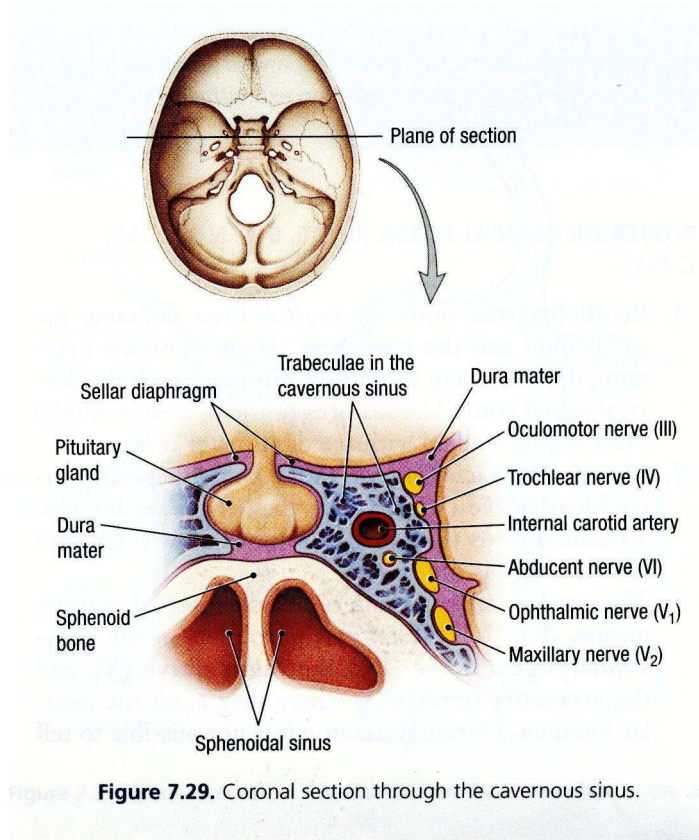

"SCALP" and Dural Sinus Anatomy



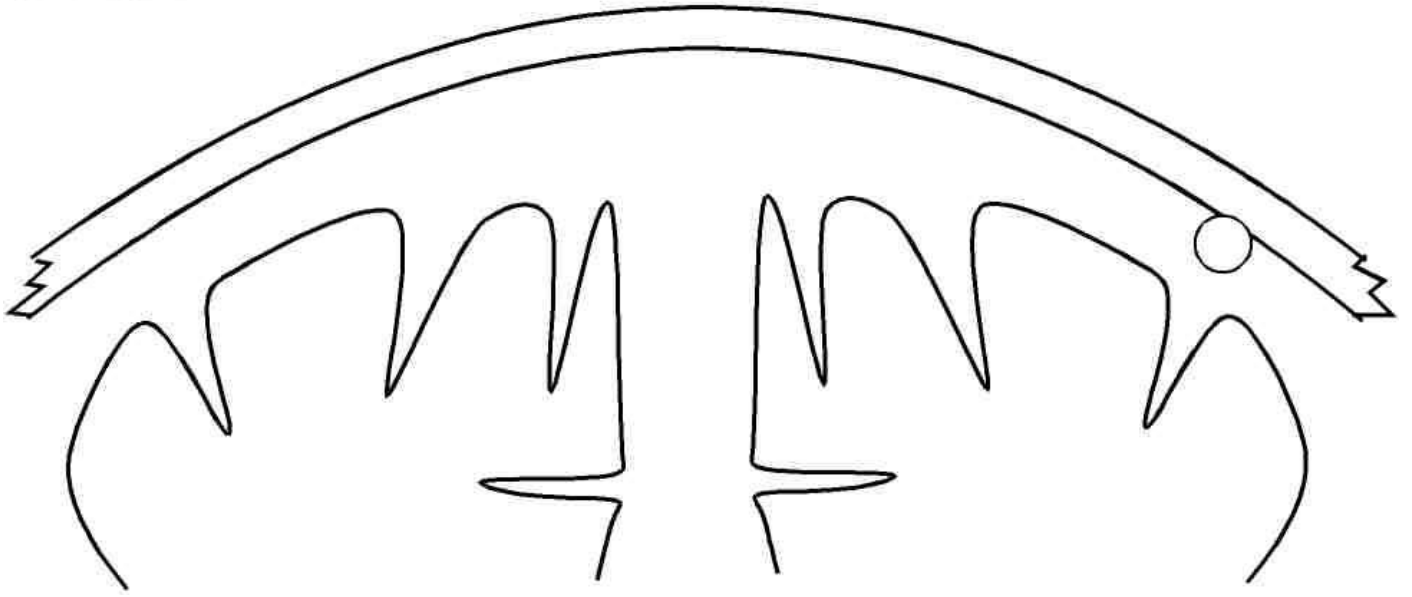

Cavernous Sinus - Coronal Section



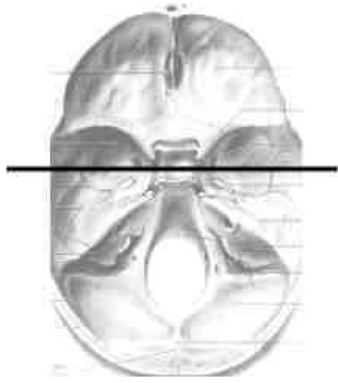

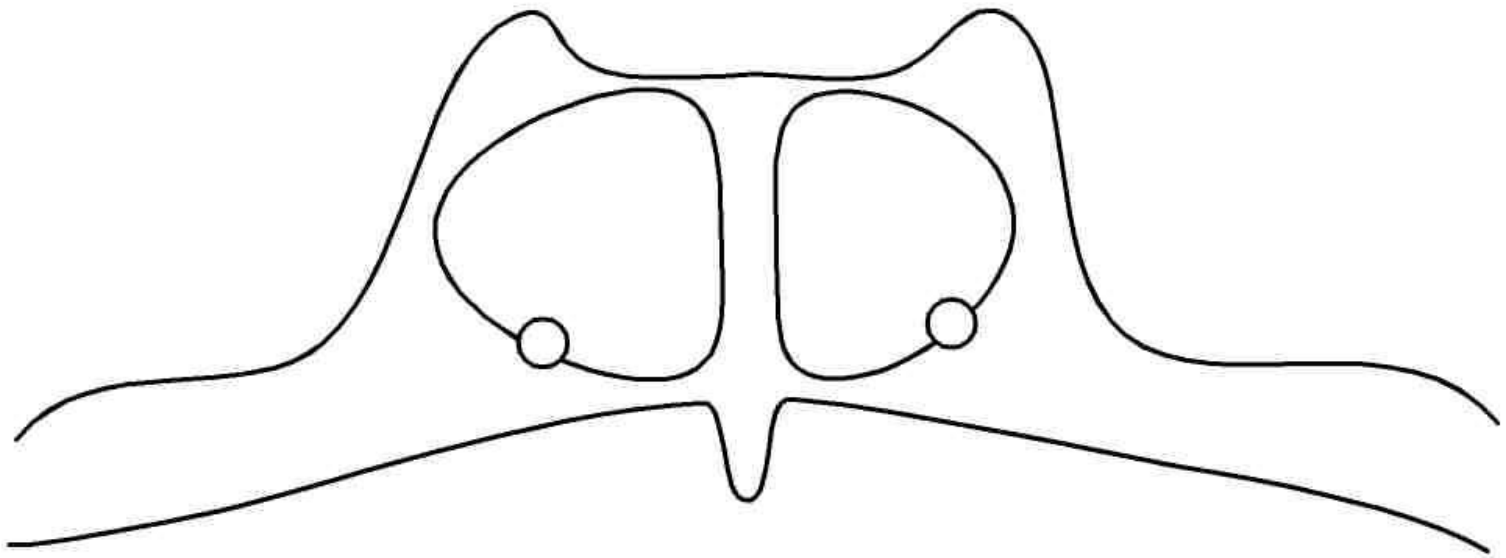

Orbital Septum and Tarsal Plates



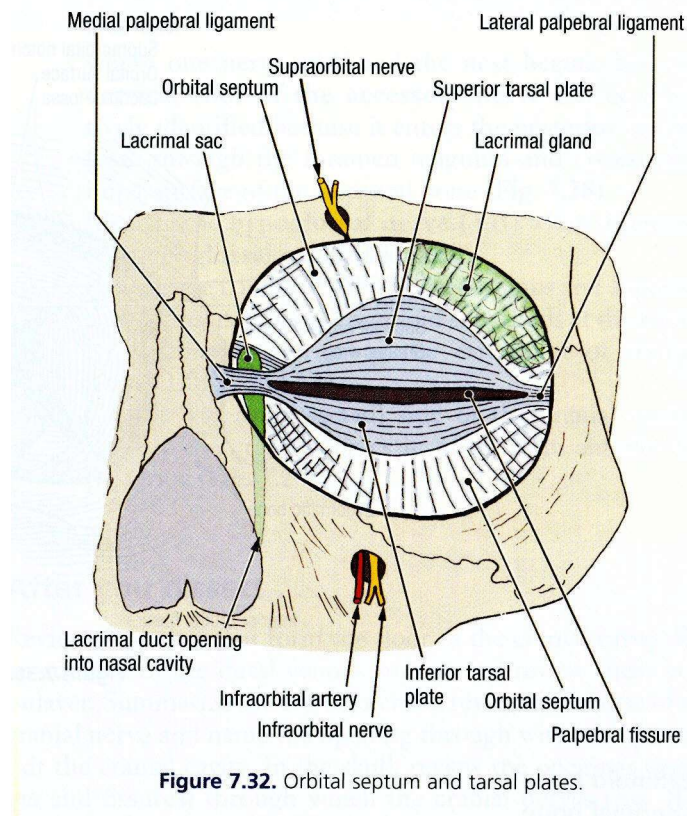

The Orbit – Saggital Section (Superior Tarsal Muscle)



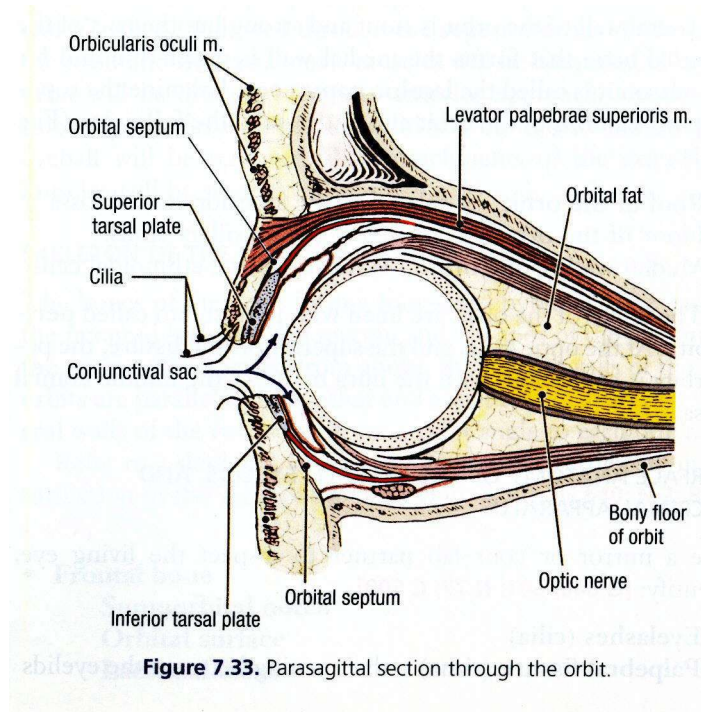

The Path of a Tear

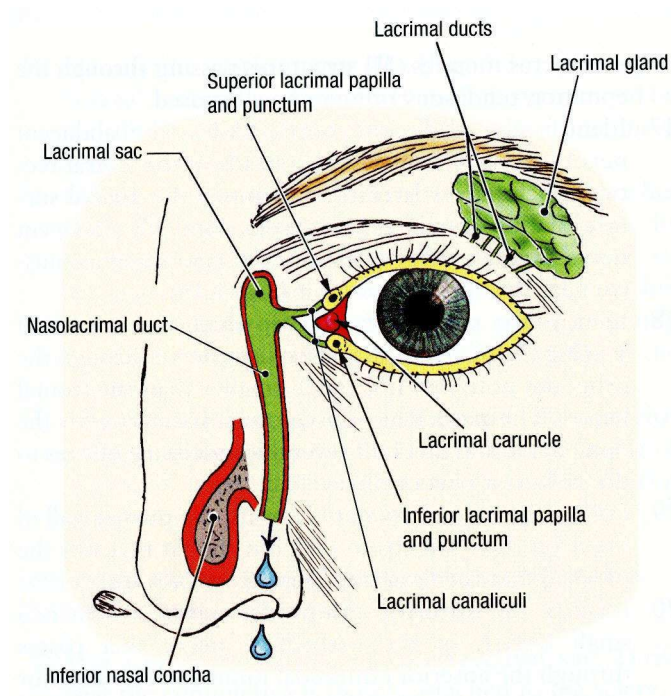

Figure 7.34. Parts of the lacrimal apparatus.

Orbit Superior View – Anterior Ethmoidal Nerve

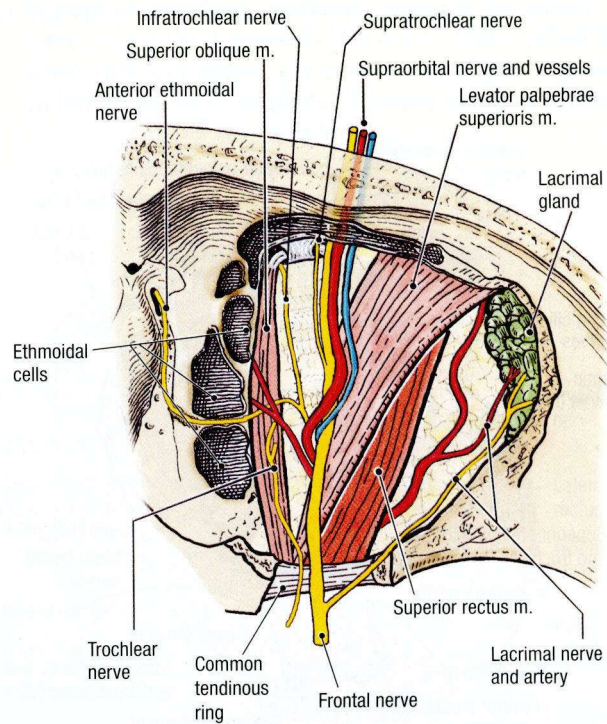

Figure 7.35. Right orbit in superior view.

The Orbit – Ciliary Ganglion

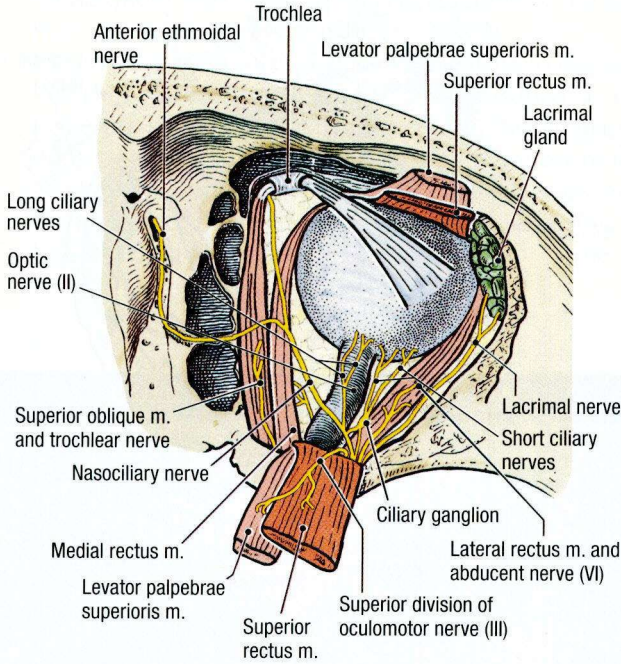

Figure 7.36. Deeper dissection of right orbit in superior view.

The Orbit – Ophthalmic Artery (Anterior Ethmoidal Artery)



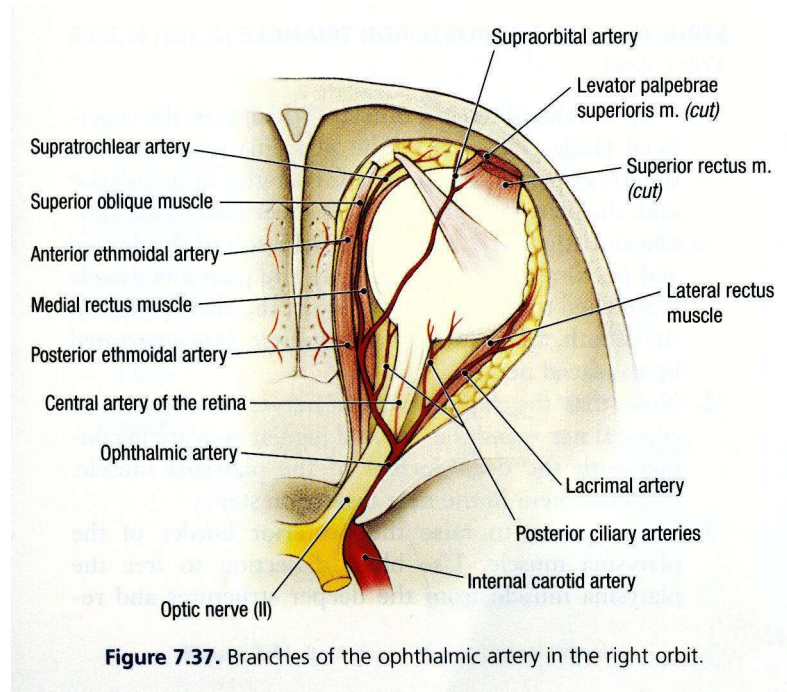

Muscles of the Left Eye (Globe)

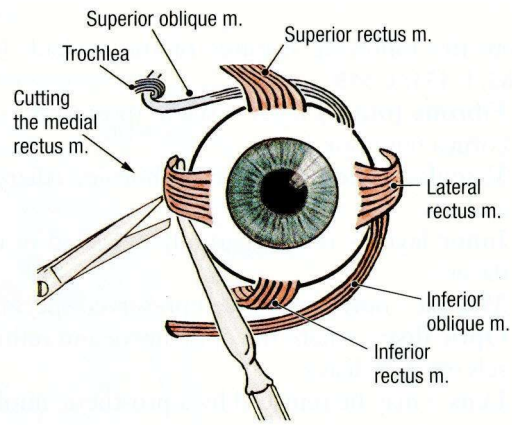

Figure 7.38. How to transect the muscles of the left eye.

Annulus Tendineus

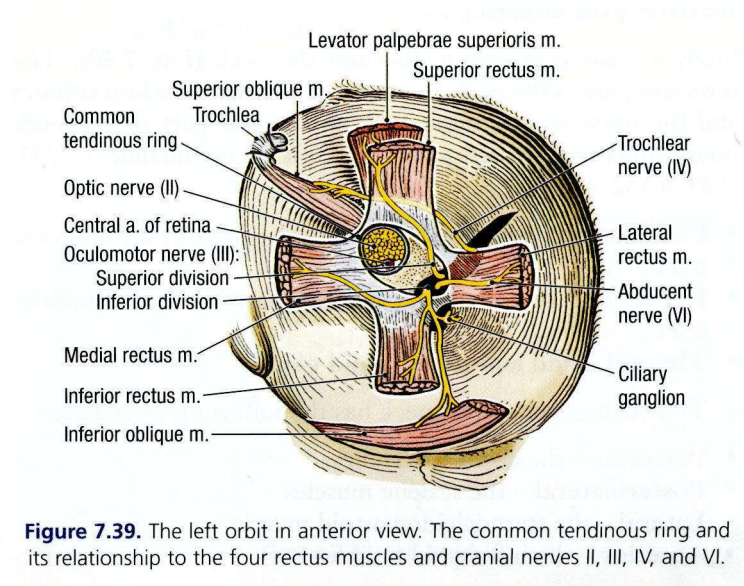

Figure 7.39. The left orbit in anterior view. The common tendinous ring and its relationship to the four rectus muscles and cranial nerves II, III, IV, and VI.