Sternoclavicular Joint



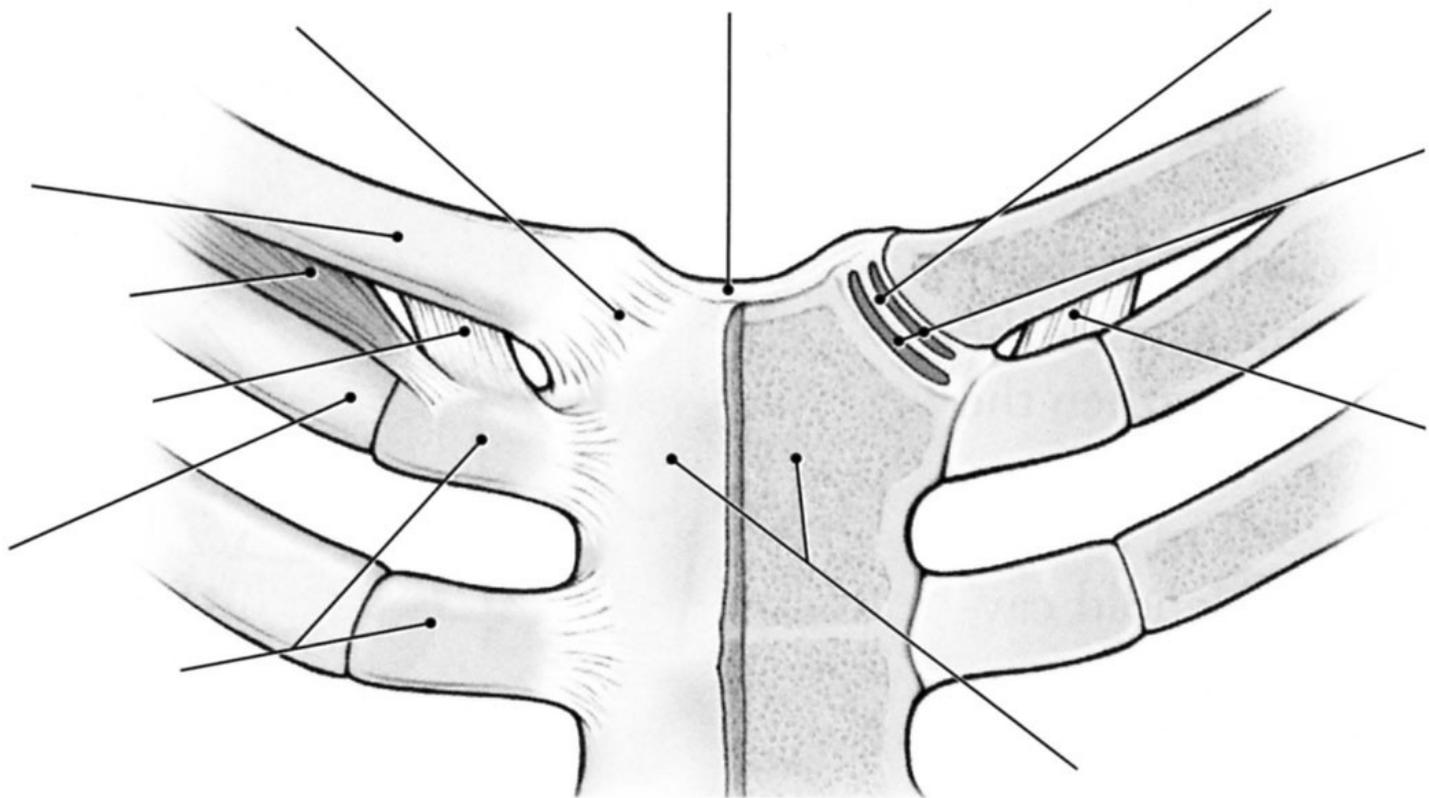

Acromioclavicular Joint



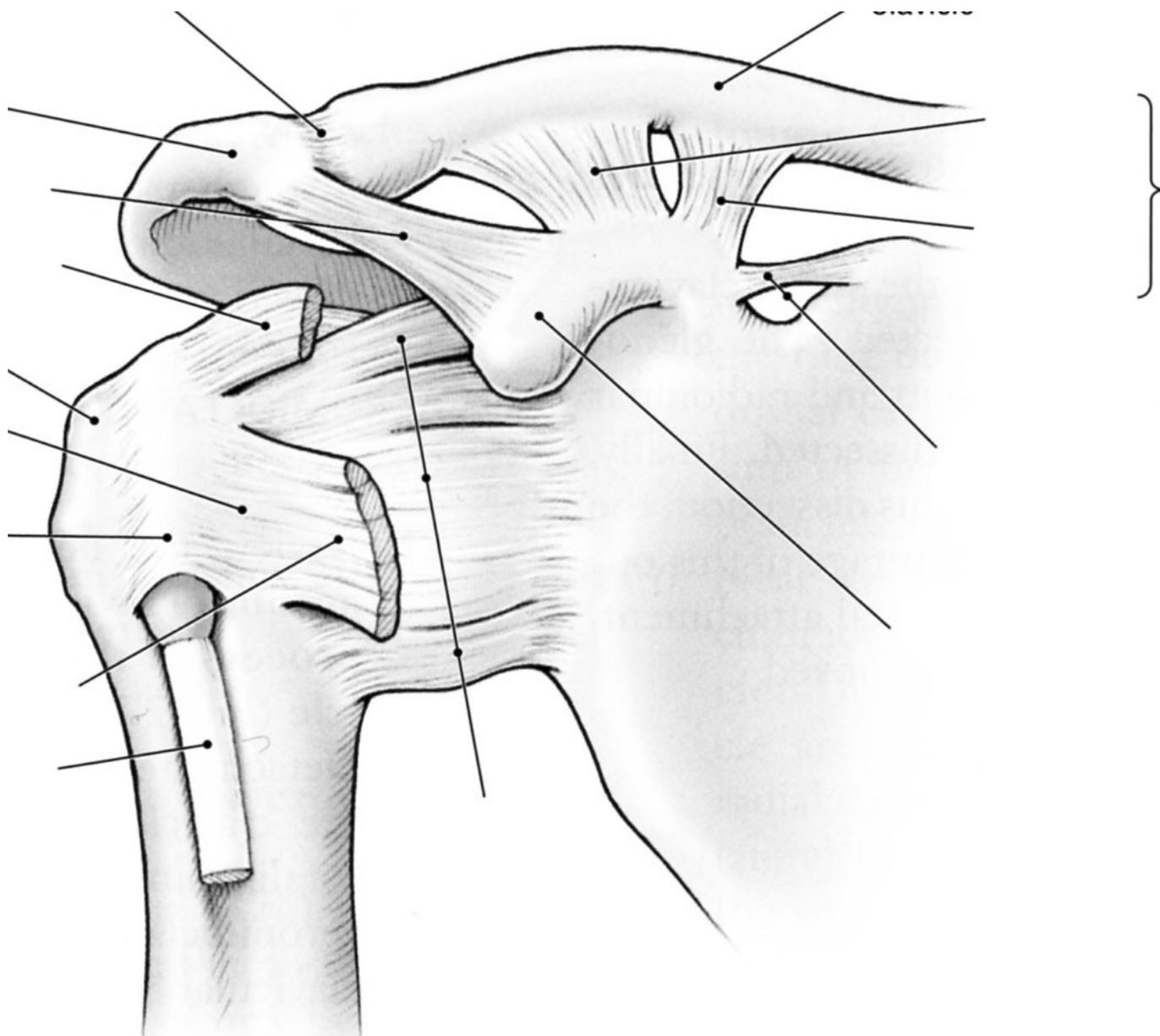

Coracoacromial Arch



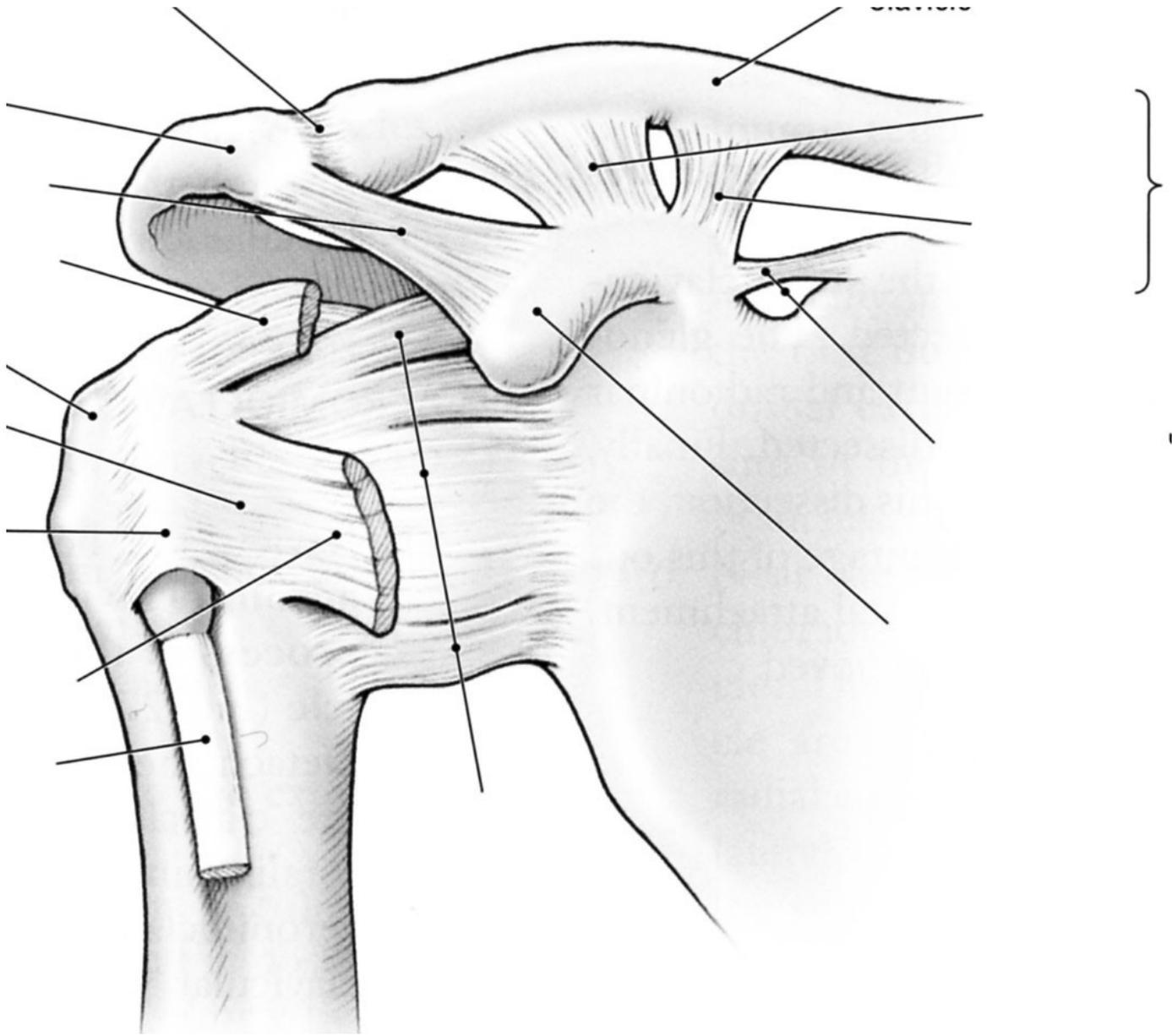

Anterior Glenohumeral Joint



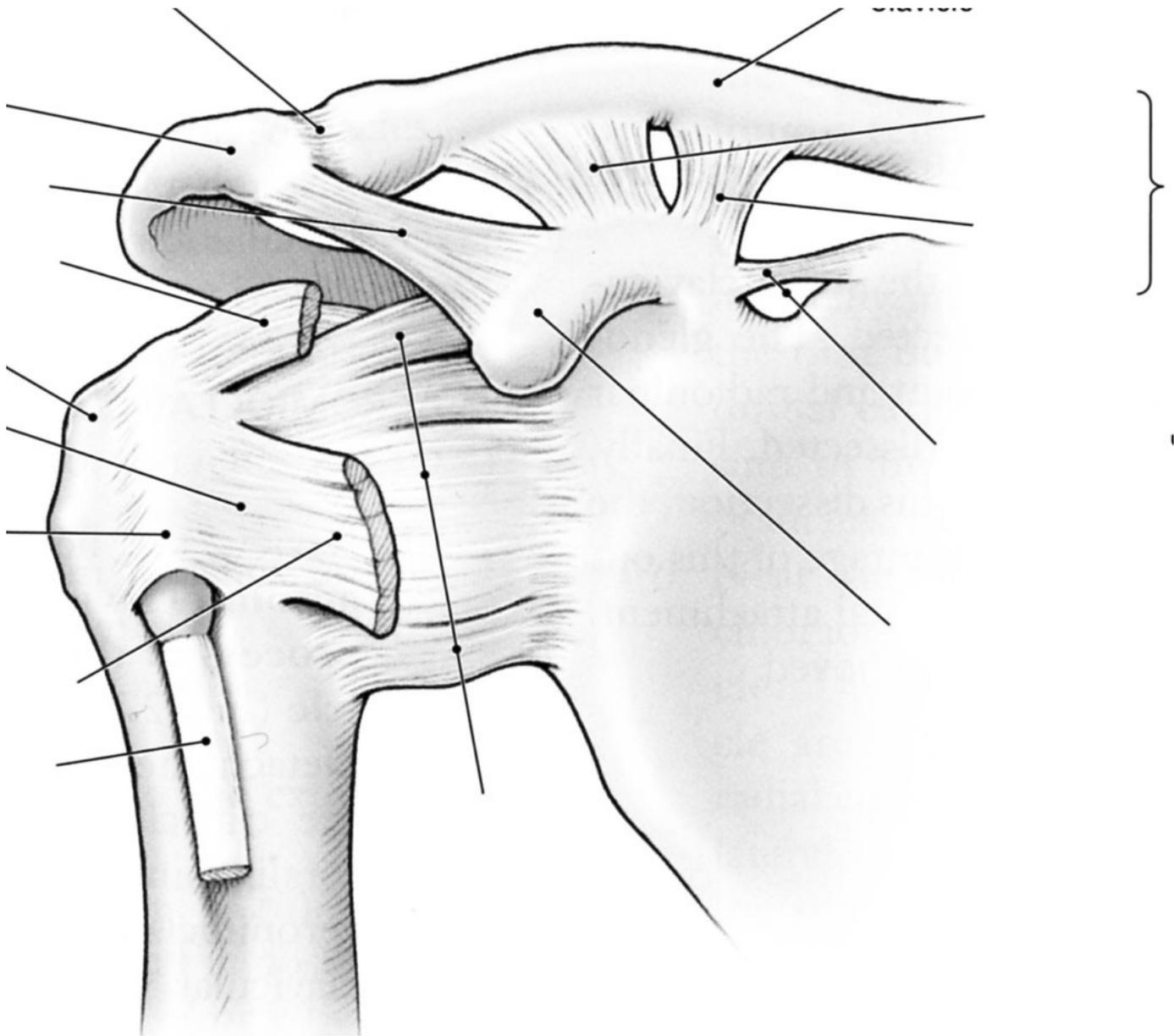

Socket of the Glenohumeral Joint



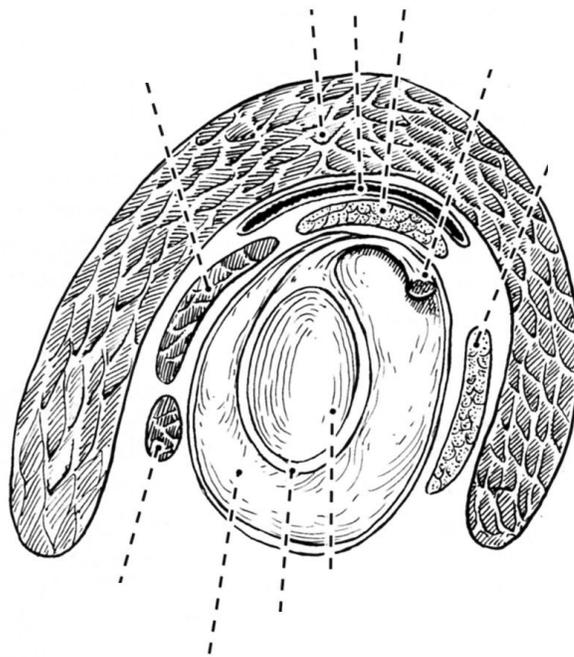

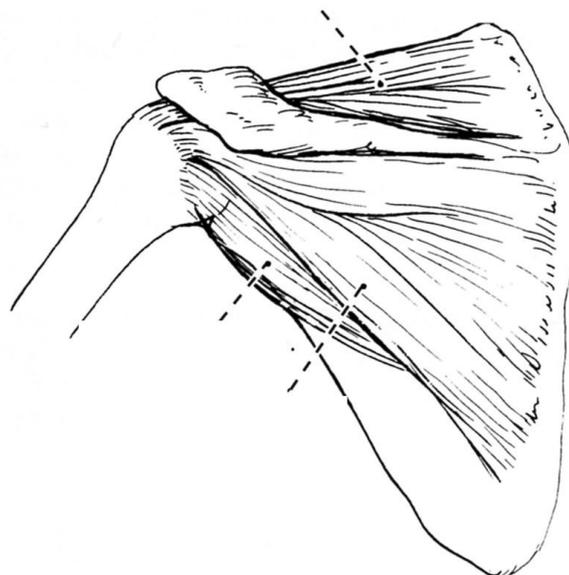

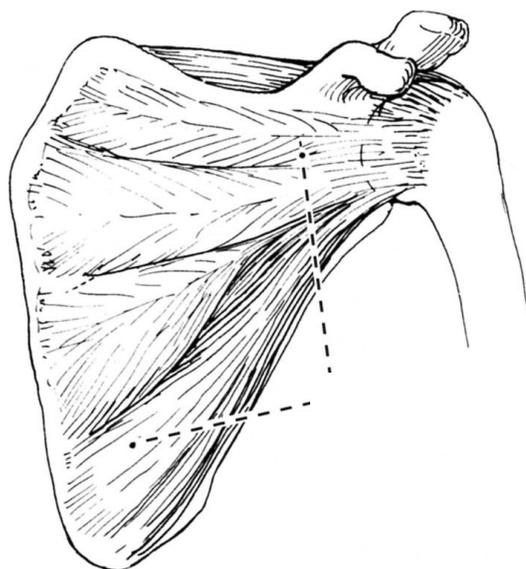

Glenohumeral Ligaments



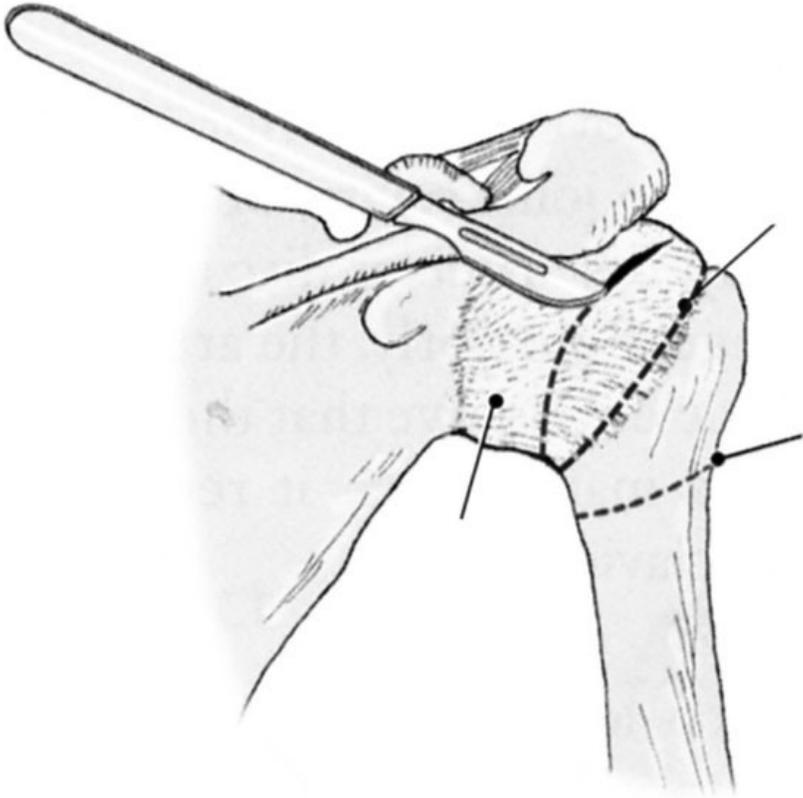

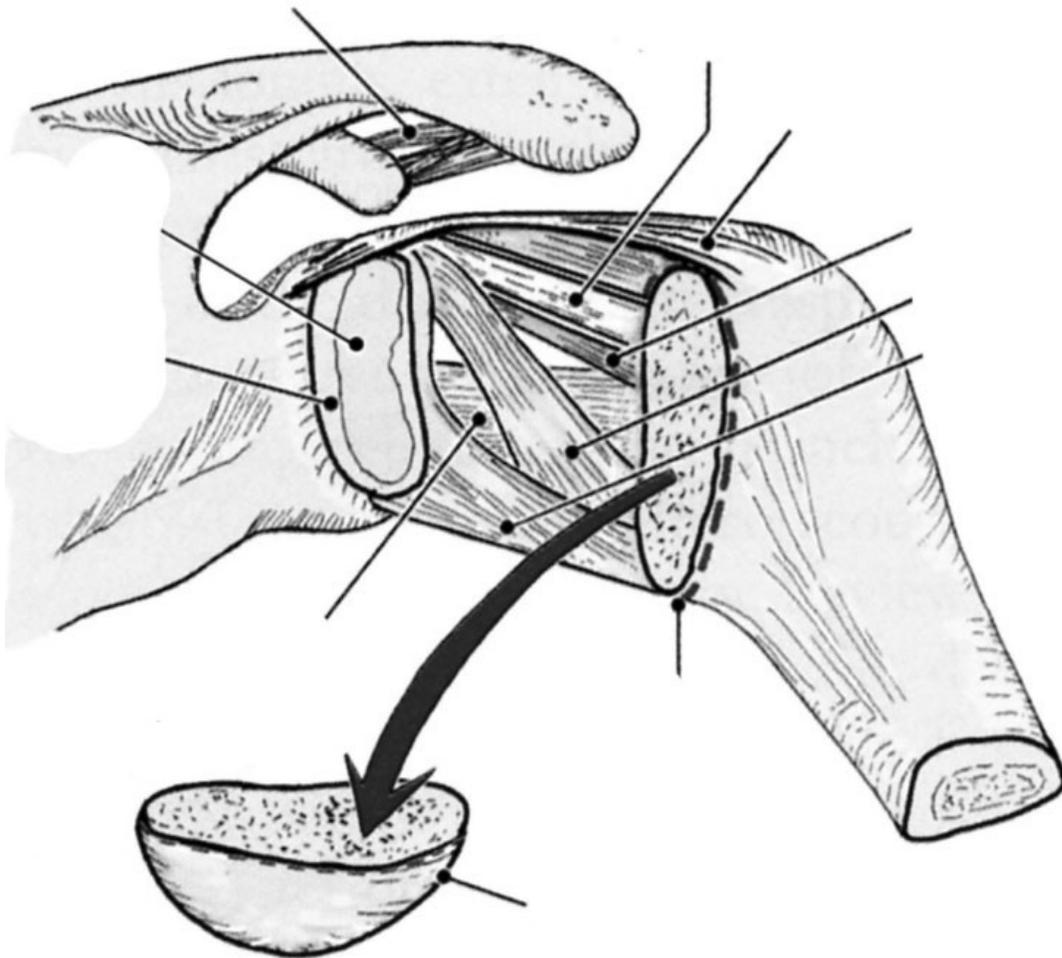

Elbow Joint and Proximal Radioulnar Joint



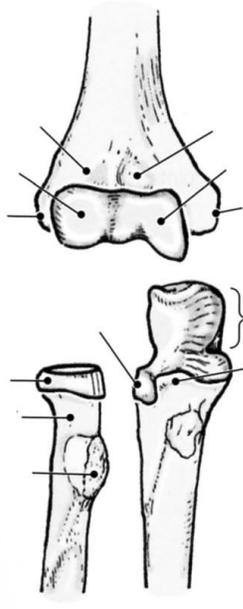

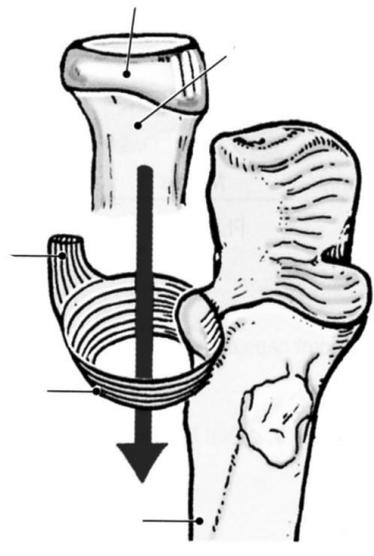

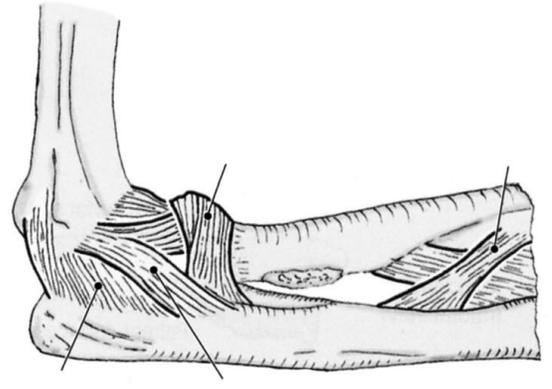

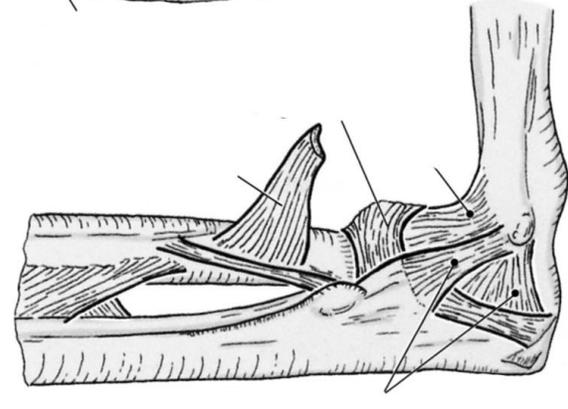

Distal Radioulnar and Wrist Joints



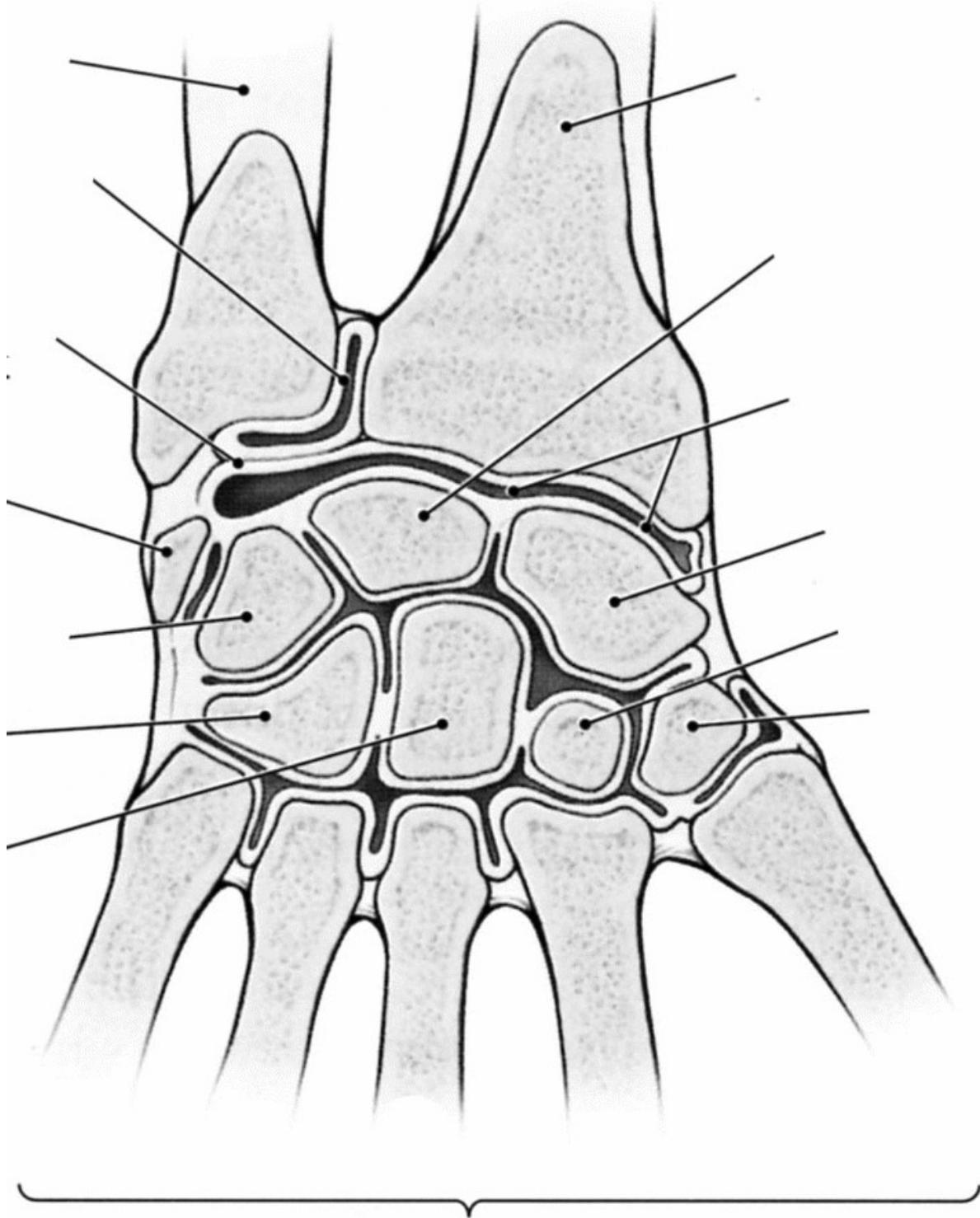

Metacarpophalangeal and Interphalangeal Joints

