#### Surface Anatomy and Boundaries

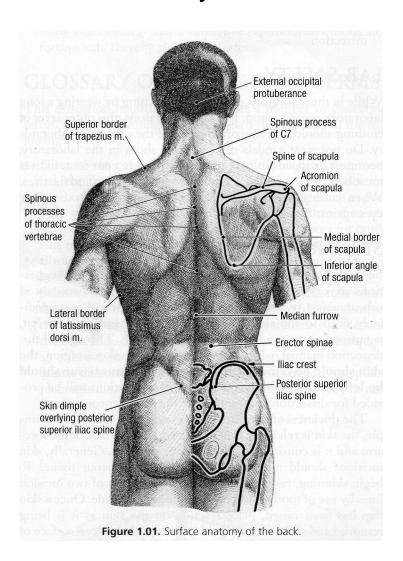

#### Skeleton of the Back - Overview

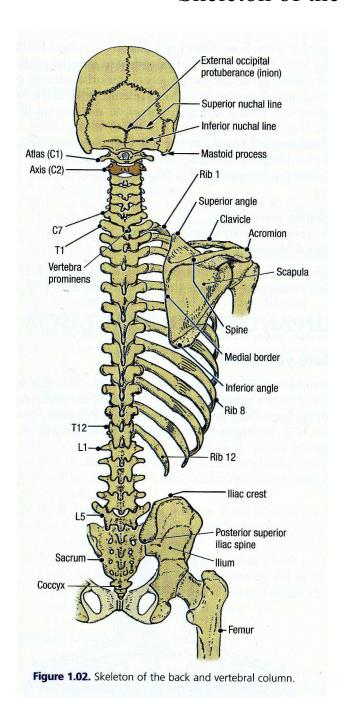

# Typical Spinal Nerve

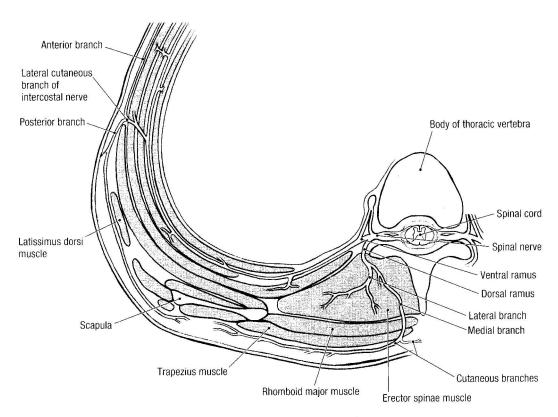

Figure 1.9. Branches of a typical spinal nerve.

## Greater Occipital Nerve and Artery

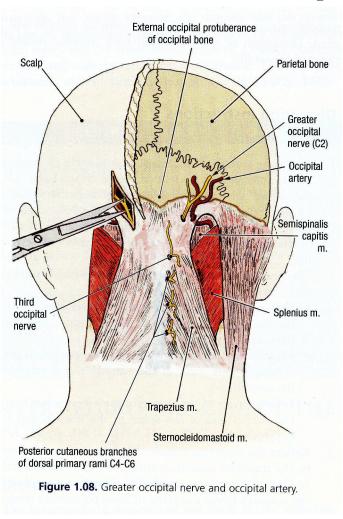

# Superficial Muscles of the Back – Trapezius and Latissiumus Dorsi

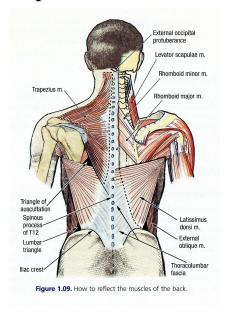

## Rotation of the Scapula

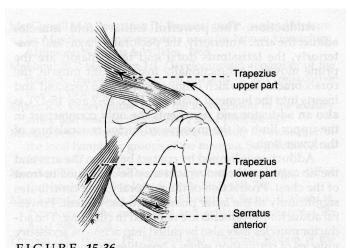

FIGURE 15-36. The muscles that rotate the scapula upward during abduction of the arm.

## Superficial Muscles of the Back – Rhomboids and Levator Scapulae

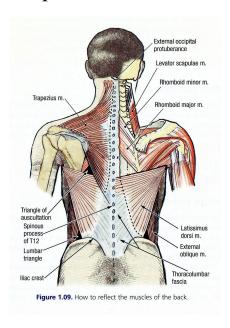

# Intermediate and Deep Muscles of the Back – Serratus Posterior Superior and Serratus Posterior Inferior

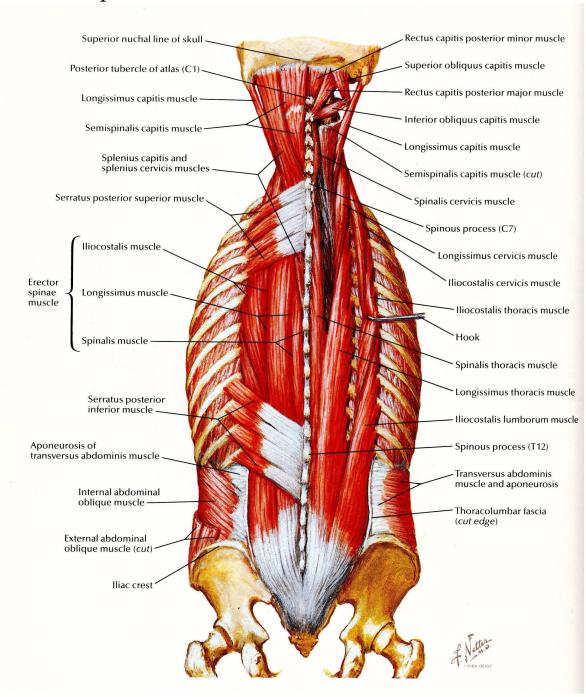

# Deep Muscles of the Back – Cervical Region

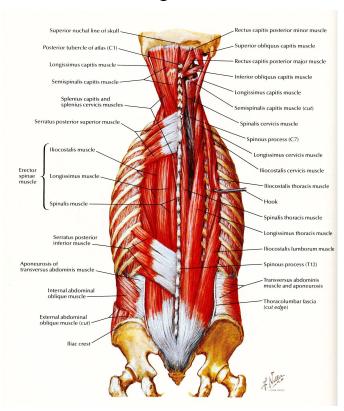

# Deep Muscles of the Back – Cervical Region

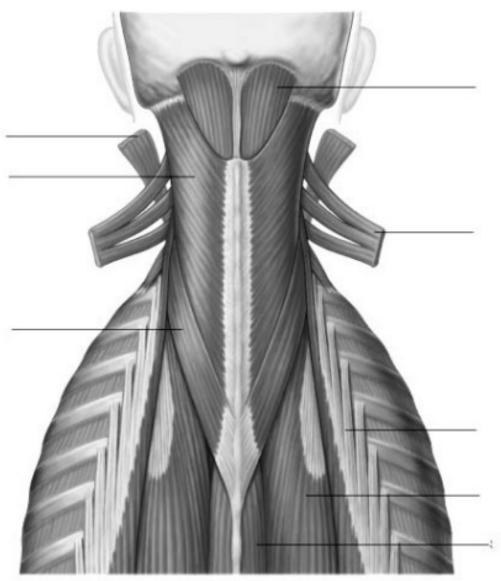

© Elsevier Ltd 2005. Standring: Gray's Anatomy 39e

# Deep Muscles of the Back – Thoracic Region

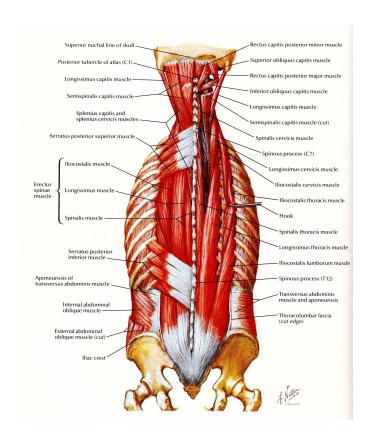

#### Deep Muscles of the Back – Transversospinal Group

